# **Systematic Review**

# Arthroscopic subtalar arthrodesis – results and complications: a systematic review

Jorge Miguel Gonzales Dutra<sup>1,2</sup>, Victor Azuréu Barcelos<sup>1</sup>, Sérgio Damião Santos Prata<sup>2</sup>, Marco Antônio Giglione Rizzo<sup>2</sup>, Ricardo Luiz Ramos Filho<sup>1</sup>, Diego Bento de Oliveira<sup>1</sup>

1. Unievangélica, Centro Universitário, Anápolis, GO, Brazil.

2. Hospital Santa Marcelina, São Paulo, SP, Brazil.

# Abstract

**Objective:** The objective of this study is to evaluate the results and complications of the subtalar arthrodesis technique conducted via arthroscopy.

**Methods:** Searches were run on PubMed/Medline and Google Scholar for publications dated from 2007 to 2020. Original articles were included that reported the results of at least one comparative postoperative scale. Methodological quality was assessed using the PRISMA tool. Union rate, complications, and the American Orthopedic Foot and Ankle Society (AOFAS) score were prioritized.

**Results:** A total of 124 references were identified and, after application of the inclusion and exclusion criteria and the PRISMA tool, 9 articles were eligible. A total of 180 patients were analyzed, with mean postoperative follow-up of 18 months (± 6) and with before and after AOFAS scores varying from 44 to 79 with p<0.001, demonstrating statistical relevance with significant improvement of AOFAS scores during the postoperative period. Deformity correction, improvement of pain, and rates of union were good and there was clinical improvement according to postoperative AOFAS scores, with few complications. However, the heterogeneous nature of studies, with variations in techniques and samples, prevents generalization of the findings.

**Conclusion:** The results of arthroscopic surgery for subtalar arthrodesis are good and rates of complications are low, but there are still few studies with high evidence levels that demonstrate the efficacy of the technique, although preliminary results are encouraging.

Level of Evidence I; Therapeutic Studies; Systematic Review.

Keywords: Arthrodesis; Subtalar joint; Arthroscopy.

# Introduction

Degenerative injuries of the subtalar joint have multiple etiologies, such as primary osteoarthrosis, posttraumatic arthritis, inflammatory arthropathy, congenital pathologies, or acquired deformities. When conservative treatment is unsuccessful, arthrodesis can relieve pain and improve functional status. Arthroscopic techniques are becoming increasingly popular, because they involve reduced surgical trauma, fewer complications, and faster recovery<sup>(1-3)</sup>.

Painful symptoms, primarily when walking on rough ground, and instability are both common, leading to loss of function and restriction of activities<sup>(4)</sup>.

Fractures of the calcaneus cause chronic pain, are incapacitating, and have uncertain prognosis. Pain may be caused by subtalar and/or calcaneocuboid arthritis, widening of the lateral wall, causing impact on the fibular tendons, malalignment of the hindfoot, loss of heel height and inclination of the talus (causing ankle pain and reducing impulse strength), in addition to damage to the fat pad of the heel and/or injury to sensory nerves of the hindfoot<sup>(5)</sup>.

The most common clinical findings of subtalar arthritis are: lateral swelling of the hindfoot, painful amplitude of subtalar movement, and altered tactile sensitivity. Diagnosis is confirmed by weightbearing X-rays of the foot in anteroposterior,

Study performed at the Unievangélica, Centro Universitário, Anápolis, GO, Brazil and Hospital Santa Marcelina, São Paulo, SP, Brazil.

Correspondence: Jorge Miguel Gonzales Dutra. Universitária Av., 2nd floor, room 211, University City, Anápolis, GO, Brazil, Zip Code: 75083-515 E-mail: jorgemiguel.uni@gmail.com. Conflicts of interest: none. Source of funding: none. Date received: May 18, 2020. Date accepted: July 14, 2020. Online: August 30, 2020.



Copyright © 2020 - Journal of the Foot&Ankle

How to cite this article: Dutra JMG, Barcelos VA, Prata, SDS, Rizzo MAG, Ramos Filho RL, Oliveira DB. Arthroscopic subtalar arthrodesis – results and complications: a systematic review. J Foot Ankle. 2020;14(2):205-10. oblique, and lateral views. Additional projections include Broden's view (showing the posterior facet of the calcaneus for assessment of the extent of arthritis), the Harris axial view (to determine whether widening of the heel is causing subfibular impact, as occurs after calcaneus fractures), and the Saltzman view (to objectively assess alignment of the calcaneus in relation to the tibia). Radiological examination is important to identify hindfoot malalignment that must be treated during surgery and to determine the loss of calcaneus height and changes to the inclination of the talus<sup>(6)</sup>.

Subtalar arthrodesis is a procedure commonly performed on the foot to reduce pain and correct deformity. It has several indications, such as: surgical treatment of primary arthritis, posttraumatic arthritis, and correction of hindfoot deformity. Causes of deformity include failure of the posterior tibial tendon which can aggravate deformity in valgus and lateral impact, causing pain in the tarsal region. Any trauma to the subtalar joint and posterior facet can lead to posttraumatic subtalar arthritis, and certain fractures of the calcaneus with severe comminution can benefit from this procedure<sup>(7-9)</sup>.

Other studies confirm that subtalar arthrodesis is a treatment option for pain caused by arthritis subsequent to fractures of the calcaneus. It was described by W. Van Stockum in 1912 and popularized by W. E. Gallie in 1943 for treatment of fractures in which there is comminution of the calcaneus. The procedure is performed to relieve subtalar joint pain, especially in patients with posttraumatic osteoarthrosis after fractures of the calcaneus or talus, or in patients with subtalar primary osteoarthrosis for acquired flatfoot, congenital deformities (tarsal coalition), neuromuscular dysfunction, or inflammatory disease<sup>(4,5,10-12)</sup>.

There are several techniques, approaches, and fixation options for subtalar arthrodesis in isolation, which can be performed as an open procedure or assisted with arthroscopy. The arthroscopic technique is limited to cases without major malalignment of the subtalar joint or major bone loss<sup>(6,13)</sup>.

The open technique for subtalar arthrodesis is used more often and results are generally favorable. It is a minimally invasive technique that theoretically preserves the blood supply to the calcaneus and the talus, reduces perioperative morbidity and can preserve the foot's proprioceptive sensitivity. However, several complications may occur because the open procedure involves removal of interosseous and periarticular ligaments and requires a lateral incision that can cause neurovascular dysfunction. The open technique involves greater risk of wound infection, of non- union, and of neurovascular injury<sup>(11,14)</sup>.

According to Vilá-Rico et al.<sup>(10)</sup>, around 30% of patients will have a degree of pseudarthrosis and bone grafts are commonly used to improve the likelihood of union. Therefore, minimally invasive techniques such as arthroscopic subtalar arthrodesis improve on the results of traditional open methods, with the advantages of preserving the blood supply to the tarsus, reducing postoperative morbidity, and preserving proprioception.

Arthroscopic arthrodesis provides surgeons with an alternative to the open technique for treatment of severe arthritis of the ankle $^{(15)}$ .

Arthroscopic procedures are less invasive than conventional open techniques and posterior arthroscopy, performed in ventral decubitus, may be more advantageous than the conventional anterior and/or lateral approaches<sup>(4,16)</sup>.

Arthroscopic subtalar arthrodesis was first described in 1992 by J. P. Tasto and was conceived of as a minimally invasive approach. The technique was used in patients with rheumatoid arthritis, degenerative osteoarthritis, and subtalar instability with paralytic disorders. Absolute contraindications include: presence of major deformities, infection, and failure of anterior union. The best-known relative contraindication is subtalar arthritis after calcaneus fracture, because of narrowing of the joint space and presence of arthrofibrosis, which make the procedure more difficult<sup>(17)</sup>.

Contraindications for this procedure are failed prior arthrodesis, deformities that require correction and/or additional procedures that cannot be performed with the patient in ventral decubitus. After the advent of this procedure, the majority of surgeons began to use lateral portals (anterolateral, posterolateral, and accessory)<sup>(14)</sup>.

Arthroscopic procedures reduce morbidity and arthroscopic subtalar arthrodesis is a surgical procedure for subtalar arthritis that achieves high union rates<sup>(12)</sup>.

This procedure demands a high level of experience with ankle and subtalar arthroscopy, which can be considered a disadvantage compared with the open procedure. Patients should be carefully selected, since malalignment of the hindfoot exceeding 15 degrees in valgus or 5 degrees in varus are contraindications for this procedure, because correction of the deformity cannot be achieved with this technique<sup>(18)</sup>.

Regardless of the approach – open or arthroscopic – nonunion of the site of subtalar arthrodesis is an unwelcome possibility. Risk factors for this outcome are: smoking, osteonecrosis, ipsilateral union of the ankle, and surgery to re-treat. Progressive arthritis of the ankle and foot has been documented after subtalar arthrodesis, but was not clinically relevant<sup>(6)</sup>.

The objective of this study is to evaluate the results and complications of arthroscopic subtalar arthrodesis treatment.

# Methods

A systematic review of the literature was conducted to evaluate the arthroscopic subtalar arthrodesis technique, in accordance with the PRISMA guidelines (Preferred Reporting Items for Systematic Reviews and Meta-Analyses. This study is registered on PROSPERO (the International Prospective Register of Systematic Reviews).

Searches were run on PubMed/Medline and Google Scholar using the keywords: "arthroscopic subtalar arthrodesis" (n=75) and "arthroscopic subtalar fusion" (n=49). Studies published from January 2007 to March 2020 were included.

Studies were selected by analyzing the title and/or abstract of all of the articles identified by the database searches. The full texts of potentially relevant studies were then retrieved .....

and assessed for eligibility. Additionally, the references of relevant studies were also searched for studies missed in the initial searches.

Studies were included that reported complication and union rates by technique used, with follow-up  $\geq$  twelve months, and which administered at least one standardized scale to assess postoperative surgical results (the American Orthopedic Foot and Ankle Society – AOFAS – Ankle Hindfoot Scale).

Studies were excluded if they were published in languages other than English, if they employed unknown or little-used techniques, were case reports, reports of experience with techniques, technical experiments on cadavers, descriptions of surgical anatomy, or articles with very poor evidence levels.

Four reviewers extracted data from the articles according to the following predefined: surname of first author, number of feet, duration of follow-up, before and after AOFAS scores, rate of union and time taken, grafting and complications (Table 1). These data were used in the analysis and discussion in this article.

# Results

A total of 124 references were identified, but after application of inclusion and exclusion criteria and the PRISMA tool, 9 articles were eligible for inclusion. The searches run with the keywords mentioned returned a total of 124 articles. After exclusion of duplicates and irrelevant articles, 23 studies were carefully analyzed by the authors. Finally, 9 articles were found to be eligible and were selected for the meta-analysis. These steps are illustrated in a flowchart (Figure 1) according to the PRISMA guidelines, to aid understanding.

The majority of the articles have level 4 evidence – with a predominance of prospective studies and studies of treatment cases. There was also 1 article with level 3 evidence, in which Rungprai compares outcomes and complications between open and arthroscopic subtalar arthrodesis techniques.

An analysis was conducted of the 9 articles selected, in which a total of 180 feet were assessed, with a mean postoperative follow-up of 18 months ( $\pm$  6) and with before and after AOFAS scores varying from 44 $\pm$ 6 to 79 $\pm$ 4 with p<0.001, demonstrating statistically relevant, significant improvement of AOFAS scores during the postoperative period (Table 2 and Figure 2).

The ages of the patients in the studies analyzed ranged from 37.8 to 50.9 years (mean: 45.2), but no correlations between age and other variables could be detected.

With regard to the relationship between postoperative AOFAS score and number of complications, no strong rela-

## Author and Surgical **AOFAS** before N **Grafting?** Follow-up Scales used **AOFAS** after Union rate Complications vear method Coulomb, 22 No Posterior ≥12 months AOFAS 46+13 76+10 91% 1 case of paresthesia of R. (2019) approach, EVA, SF-12 the tibial nerve and 1 of 2 screws the sural nerve 2 cases symptomatic hardware. 2 did not achieve union Albert,A. 10 Yes Posterior ≥12 months AOFAS 47 (22-65) 78 (60-91) 100% 2. Lateral submaleolar (2011) approach, entrapment 2 screws Amendola 11 Posterior ≥24 months AOFAS 36 (19-57) 86 (78-94) 91% 1 did not achieve union, Yes A. (2007) 1 symptomatic hardware approach, 2 screws El Shazly O. Posterior AOFAS 74 100% 10 No >24 months 38 1. neuroma (2009)approach. 1 screw Glanzmann 41 100% Posterior >24 months AOFAS 53 (22-69) 84 (41-94) 10. Symptomatic Yes M. (2007) approach. hardware: 3. ankle pain: 1 fibular tendinitis 1 screw Lee K. 16 Posterior ≥12 months AOFAS, 35±7 85±7 94% 1, did not achieve union No (2010) approach, Angus & Cowell 2 screws Vilá-Rico 37 No Posterior ≥24 months AOFAS 49±11 76±8 92% 1. superficial infection: (2018) approach, 2, symptomatic hardware; 1 or 2 screws 3, did not achieve union AOFAS & 80±5 Martín Oliva 43+9 1, reversible neuropraxia; 19 Posterior >24 months 94% No (2017)approach, EVA 2, implants removed; 2 screws 1 did not achieve union Thaunat M. 14 No Posterior ≥12 months AOFAS 51±10 77±9 3 did not achieve union; 1 (2011)sural paresthesia approach, 78% 1 or 2 screws

## Table 1. Characteristics of studies and surgical methods

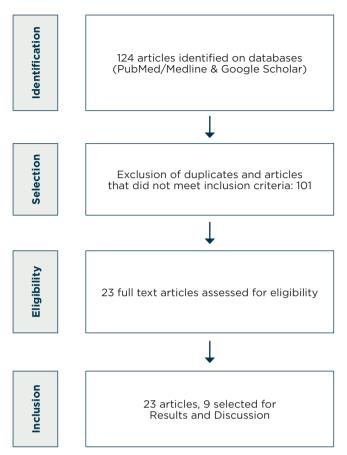

Figure 1. PRISM flowchart (adapted) illustrating process of selection of articles.

tionship was observed according to the Pearson correlation coefficient (used to measure correlations between numerical variables). Complications cited in the studies included: superficial infection, neuropraxia, neuropathic pain, neuroma, and fibular tendinitis.

# **Discussion**

The rate of union after arthroscopic subtalar arthrodesis found in the studies analyzed was 93%±7 (range: 78% to 100%), which is compatible with Lee et al.<sup>(12)</sup>, who report that arthroscopic subtalar arthrodesis is an acceptable surgical procedure for isolated subtalar arthritis, with union rates of 94% (range: 91% to 100%).

Also in the abovementioned study by Lee et al.<sup>(12)</sup>, the mean time taken for union was 11 weeks (range: 8 to 16 weeks). The time to union found in the studies reviewed here was 10.3 weeks (range: 7 to 12.5 weeks). In a different study, union rates were reported that ranged from 65% to almost 100%, depending on whether bone grafts were added, on patient selection, and on operating technique<sup>(19)</sup>.

Variable	Mean	Standard deviation
AOFAS after	79.5	4.4
AOFAS before	44.2	6.6
Union rate	93%	6.9
Time to union (weeks)	10.3	1.7
Complications per study	4.4	4

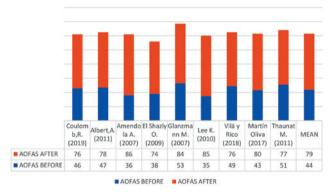

AOFAS BEFORE X AFTER

Figure 2. Comparison of AOFAS before vs. AOFAS after.

In turn, a consecutive series of 65 patients treated with arthrodesis reported by Vilá-Rico et al.<sup>(5)</sup> had mean follow-up of 57.5 months and union was achieved in 62 patients (95.4%) after a mean of 12.1 weeks, while nine patients (13.8%) exhibited complications (superficial infection of the wound, need for removal of prominent screws because of pain, and failure to achieve union).

According to Vilá y Rico et al.<sup>(19)</sup>, failure to achieve union is one of the most feared complications and surgeons recommend debridement of joint surfaces and addition of bone grafting to avoid it. The majority of authors reported mean AOFAS scores in the postoperative period in the range of 70 to 76 points, although some achieved mean postoperative AOFAS scores exceeding 80 points.

Amendola et al.<sup>(11)</sup> described a series of 11 patients who were treated with arthroscopic posterior subtalar arthrodesis using bone grafting, with just one union failure in a mean period of 10 weeks. Moreover, Albert et al.<sup>(4)</sup> reported a series of 10 patients treated with bone grafting who were followed-up prospectively for a minimum of 1 year (range: 12 to 31 months), among whom there was a 100% union rate in a mean time of just 7 weeks. Union had occurred in all cases within 9 weeks, without complications and mean AOFAS score improved from 47 to 78. .....

Martín Oliva et al.<sup>(14)</sup> confirm that many researchers have used the arthroscopic technique and reported high rates of union and few complications.

Initially, arthroscopic subtalar arthrodesis was only used in cases of subtalar osteoarthrosis in isolation, with no malalignment. However, over time, indications have been expanded to include increasingly severe deformities and a range of different pathologies. The lateral and posterior techniques are reproducible and are associated with very low rates of iatrogenic complications. The procedure has also gained popularity because of evidence of bone union in more than 90% of cases, shorter healing times, a simpler postoperative course, and fewer complications than with open surgery<sup>(20)</sup>.

Posterior arthroscopic subtalar arthrodesis achieves significant improvement in pain scores and a good level of patient satisfaction, confirming the good union results<sup>(1)</sup>.

Rungprai et al.<sup>(21)</sup> conducted a study with level 3 evidence, involving retrospective review of the medical records of 121 patients (129 feet) who underwent subtalar arthrodesis with the open technique (60 feet in 57 patients) or the arthroscopic technique (69 feet in 64 patients) from 2001 to 2014. They did not observe significant differences between groups in terms of the rate of union or time taken for union when analyzed by different screw sizes and types of bone graft. Return to work, to activities of daily life, and to sporting activities were earlier in the arthroscopic arthrodesis group.

With regard to relationships between grafting and other variables (grafting against union rate, against time to union in weeks, and against postoperative AOFAS scores), there was no statistical basis for determination of any relationship, because each study reported a different observation.

Albert et al.<sup>(4)</sup> commented that, since arthroscopy cannot be used for structural bone grafting, it would be better to treat significant deformities of the hindfoot with the open procedure.

There is not yet any consensus on the most effective technique for subtalar arthrodesis<sup>(22)</sup>, although excellent results have been demonstrated with arthroscopy.

In the past, double arthrodesis (subtalar and talonavicular) or triple arthrodesis (subtalar, talonavicular, and calcaneocuboid) were the preferred treatments for subtalar arthritis with major deformity. However, since the function of the talonavicular joint has a great influence on the overall function of the hindfoot, subtalar arthrodesis only has become the option of choice, to preserve hindfoot mobility and reduce the risk of secondary degenerative disease of the neighboring joints<sup>(14,23)</sup>.

One of the most unwelcome complications of arthrodesis is failure to achieve union and for this reason many surgeons prefer to use the open approach, to guarantee adequate debridement of all affected joint surfaces. However, problems involving the soft tissues can occur and infections are common after open surgery  $^{\left( 10\right) }.$ 

In the study by Vilá-Rica et al.<sup>(10)</sup>, arthroscopic subtalar arthrodesis was shown to achieve higher union rates without the need for supplementation by bone grafting and lower rates of complications than open techniques, in addition to being a safe and reliable procedure, providing that the surgical technique is followed rigorously. The AOFAS scores improved significantly in all patients and patient satisfaction was high, even among patients followed for more than 5 years.

Several published series have proved the safety and efficacy of arthroscopic subtalar arthrodesis, but the majority of them included patients with varied indications, both posttraumatic and non-traumatic. The ideal would be to conduct a study comparing open and arthroscopic arthrodesis, but it would be difficult to run such a study prospectively, in view of the low numbers of cases in the majority of published case series<sup>(5)</sup>.

In general, the studies observed good correction of deformities, with improvement of pain, good union rates, clinical improvement according to postoperative AOFAS scores, and low rates of complications. However, because of the heterogeneous nature of the studies, with variations in the techniques used and the samples studied, findings cannot be generalized.

Vilá y Rico et al.<sup>(9)</sup> explain that arthroscopic techniques cause less damage to soft tissues, preserving local vascularization and proprioception, which promotes union and faster recovery, in addition to reducing pain and shortening hospital stays. They also confirm that although the safety and efficacy of the technique have been confirmed in several different studies, the majority of series are limited to small numbers of patients with variables indications for subtalar arthrodesis, preventing comparisons between them.

The results of this review confirm the hypothesis that the arthroscopic technique is a reliable option for achieving consistent union, with low rates of complications and high level of patient satisfaction.

# Conclusion

As observed, subtalar arthrodesis can be performed using open or arthroscopic techniques. It was possible to conclude that arthroscopic surgery for subtalar arthrodesis achieves good results with low rates of complications, but that there are few studies with high evidence levels that confirm the efficacy of the technique, although preliminary results are encouraging.

The arthroscopic technique is safe and effective and achieves significant clinical improvement in patients with indications for subtalar arthrodesis. Dutra et al. Arthroscopic subtalar arthrodesis - results and complications: a systematic review

Authors' contributions: Each author contributed individually and significantly to the development of this article: JMGD \*(https://orcid.org/0000-0002-9290-1644) conceived and planned the activities that led to the study, wrote the article, interpreted the results of the study, participated in the review process, approved the final version; VAB \*(https://orcid.org/0000-0001-6595-9413) conceived and planned the activities that led to the study, approved the final version; SDSM \*(https://orcid.org/0000-0001-5957-527X) wrote the article, participated in the review process; MSGR \*(https://orcid.org/0000-0002-7424-9074) wrote the article, participated in the review process; RLRF \*(https://orcid.org/0000-0002-3110-3155) wrote the article, participated in the review process; DBO \*(https://orcid.org/0000-0002-2322-4598) wrote the article, participated in the review process. \*ORCID (Open Researcher and Contributor ID) D.

# References

- Coulomb R, Hsayri E, Nougarede B, Marchand P, Mares O, Kouyoumdjian P, et al. Do clinical results of arthroscopic subtalar arthrodesis correlate with CT fusion ratio? Orthop Traumatol Surg Res. 2019;105(6):1125-9.
- 2. Muraru GM, Carvajal PF. Arthroscopic arthodesis of subtalar joint. Foot Ankle Clin. 2011;16(1):83-90.
- Wagner E, Melo R. Subtalar arthroscopic fusion. Foot Ankle Clin. 2018;23(3):475-83.
- Albert A, Deleu PA, Leemrijse T, Maldague P, Devos Bevernage B. Posterior arthroscopic subtalar arthrodesis: ten cases at one-year follow-up. OrthopTraumatol Surg Res. 2011;97(4):401-5.
- Vilá-Rico J, Ojeda-Thies C, Mellado-Romero MÁ, Sánchez-Morata EJ, Ramos-Pascua LR. Arthroscopic posterior subtalar arthrodesis for salvage of posttraumatic arthritis following calcaneal fractures. Injury. 2018;49(suppl 2):S65-70.
- 6. Ferrao PN, Saragas NP, Strydom A. Isolated subtalar arthrodesis. JBJS Essent Surg Tech. 2016;6(1):e12.
- Patel NB, Blazek C, Scanlan R, Manway JM, Burns PR. Common pitfalls in subtalar joint preparation for arthrodesis via sinus tarsi approach. J Foot Ankle Surg. 2020;59(2):253-7.
- Wirth SH, Zimmermann SM, Viehöfer AF. Open technique for in situ subtalar fusion. Foot Ankle Clin. 2018;23(3):461-74.
- Yang C, Xu X, Zhu Y, Liu J, Wei B. A long-term study of the effect of subtalar arthrodesis on the ankle and hindfoot joints. J Am Podiatr Med Assoc. 2016;106(1):47-53.
- Vilá-Rico J, Mellado-Romero MA, Bravo-Giménez B, Jiménez-Díaz V, Ojeda-Thies C. Subtalar arthroscopic arthrodesis: technique and outcomes. Foot Ankle Surg. 2017;23(1):9-15.
- Amendola A, Lee K-B, Saltzman CL, Suh J-S. Technique and Early Experience with Posterior Arthroscopic Subtalar Arthrodesis. Foot Ankle Int. 2007;28(3):298-302.
- Lee KB, Park CH, Seon JK, Kim MS. Arthroscopic subtalar arthrodesis using a posterior 2-portal approach in the prone position. Arthroscopy. 2010;26(2):230-8.

- Roster B, Kreulen C, Giza E. Subtalar joint arthrodesis: open and arthroscopic indications and surgical techniques. Foot Ankle Clin. 2015;20(2):319-34.
- Martín Oliva X, Falcão P, Fernandes Cerqueira R, Rodrigues-Pinto R. Posterior arthroscopic subtalar arthrodesis: clinical and radiologic review of 19 cases. J Foot Ankle Surg. 2017;56(3): 543-6.
- Duan X, Yang L, Yin L. Arthroscopic arthrodesis for ankle arthritis without bone graft. J Orthop Surg Res. 2016;11(1):154.
- Walter RP, Walker RW, Butler M, Parsons S. Arthroscopic subtalar arthrodesis through the sinus tarsi portal approach: A series of 77 cases. Foot Ankle Surg. 2018;24(5):417-22.
- El Shazly O, Nassar W, El Badrawy A. Arthroscopic subtalar fusion for post-traumatic subtalar arthritis. Arthroscopy. 2009;25(7): 783-7.
- Glanzmann MC, Sanhueza-Hernandez R. Arthroscopic subtalar arthrodesis for symptomatic osteoarthritis of the hindfoot: a prospective study of 41 cases. Foot Ankle Int. 2007;28(1):2-7.
- Vilá y Rico J, Jiménez Díaz V, Bravo Giménez B, Mellado Romero MÁ, Ojeda Thies C. Results of arthroscopic subtalar arthrodesis for adult acquired flatfoot deformity vs posttraumatic arthritis. Foot Ankle Int. 2016;37(2):198-204.
- 20. Lopes R, Andrieu M, Bauer T. Arthroscopic subtalar arthrodesis. Orthop Traumatol Surg Res. 2016;102(suppl 8):S311-6.
- Rungprai C, Phisitkul P, Femino JE, Martin KD, Saltzman CL, Amendola A. Outcomes and complications after open versus posterior arthroscopic subtalar arthrodesis in 121 patients. J Bone Joint Surg Am. 2016;98(8):636-46.
- Mansur H, Paiva J, Castro Junior IM. Artrodese subtalar: um segundo parafuso aumenta a taxa de consolidação? Sci J Foot Ankle. 2019;13(supl 1):35S.
- Wu B, Huang G, Ding Z. Application strategy of ankle and hindfoot arthrodesis. Zhongguo Xiu Fu Chong Jian Wai Ke Za Zhi. 2016;30(4):514-7.